

Case report

Laparoscopic nephron sparing surgery on a patient with extreme body deformation due to cerebral palsy. Is this justified when the tumor biopsy is unavailable?

Mirosław Łesiów¹, Michał Borowik¹, Robert Liss¹, Maciej Prządzik¹, Roman Łesiów¹, Radosław Grabysa^{2,3}, Maciej Michalak⁴, Marek Roslan¹

¹ Department of Urology, Faculty of Medicine, University of Warmia and Mazury, Regional Hospital of Ministry of Internal Affairs and Administration, Olsztyn, Poland

² Department of Internal Medicine, Gastroenterology and Oncological Cardiology, Regional Hospital of Ministry of Internal Affairs and Administration, Olsztyn, Poland

³ Pulmonology Clinic, Collegium Medicum, University of Warmia and Mazury, Olsztyn, Poland

⁴ Department of Radiology, Faculty of Medicine, University of Warmia and Mazury, Regional Hospital of Ministry of Internal Affairs and Administration, Olsztyn, Poland

Correspondence:

Marek Roslan
Department of Urology,
Faculty of Medicine, University
of Warmia and Mazury
10-719 Olsztyn, Poland,
Oczapowskiego 2
e-mail: mroslan@gumed.edu.pl
phone: +48 895 234 913
fax: +48 895 234 456

Received:

27.02.2022

Accepted:

31.02.2022

DOI: 10.24292/01.OR.121310322

Copyright © Medical Education.

All rights reserved.

ABSTRACT

Abdominal surgery on patients with significant body malformation is often a challenge for an operative team. Particularly, when patient presents lesions suspected for malignancy but benign disease cannot be excluded. In the reported case the patient suffered from cerebral palsy and had extreme spinal distortion with significant displacement of internal organs. Solid renal mass was detected incidentally, but because of body deformation the biopsy to assess pathological status could not be performed. The decision to perform surgery was made and the patient underwent successful laparoscopic partial nephrectomy. Pathology examination of the specimen revealed renal cell carcinoma grade 2.

Key words: cerebral palsy, kidney cancer, laparoscopy, nephron sparing surgery

CLINICAL IMAGE

In June 2020, a 50-year-old man with infantile cerebral palsy was admitted to our center due to a 52 mm in diameter solid renal mass located in upper pole of the left kidney (fig. 1).

FIGURE 1.

Chest and abdomen computed tomography showed significant kyphoscoliosis and a solid renal mass in upper pole of the left kidney.



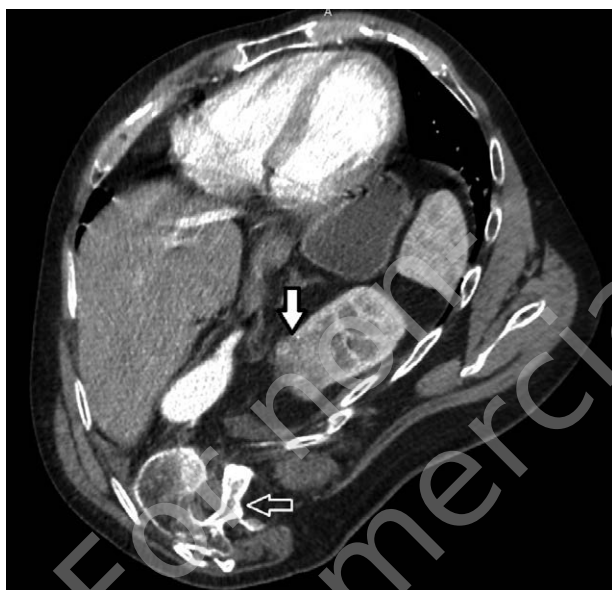

Because the biopsy to define the histopathology of the tumor was unavailable and observation could not be accepted, the detailed assessment of the patient was performed. The overall status was good, the circulatory and respiratory systems were efficient and no anatomical contraindications for general anesthesia were found.

Anatomical considerations revealed the 6 points RENAL score tumor located at the 6–7 rib level and no left lumbar space (fig. 2), then standard open procedures (laparotomy or lumbotomy) seemed to be difficult and potentially unsuccessful.

FIGURE 2.

Computed tomography image shows high location of the tumor – at the level of 6–7 ribs and no free space in the left lumbar area.

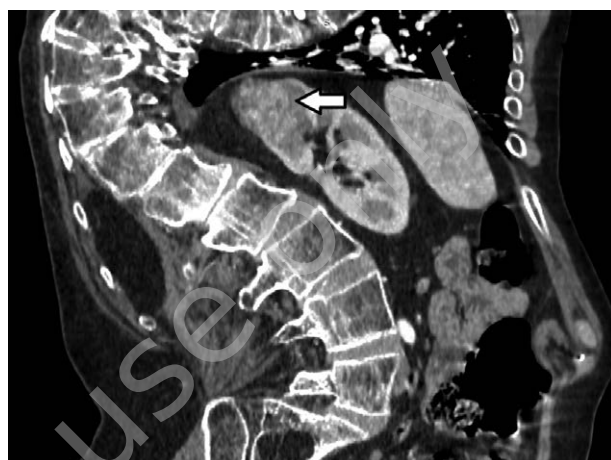

Due to our center experience in minimally invasive techniques the patient was offered a laparoscopic approach for nephron sparing surgery (NSS). This procedure was also indicated because of the risk of chronic kidney disease, that is often diagnosed in such patients [1]. The patient was placed in supine position with elevated left side. Four trocars were inserted transabdominally. The procedure was performed in a standard manner (fig. 3 A–E).

FIGURE 3.

Laparoscopic nephron sparing surgery for renal tumor: dissection of the kidney (A), clamping renal artery (B), resection of the tumor (C), suturing of the renal parenchyma with an absorbable barbed 2/0 V-Loc stitch (D), covering the renal defect with hemostatic agent (E).





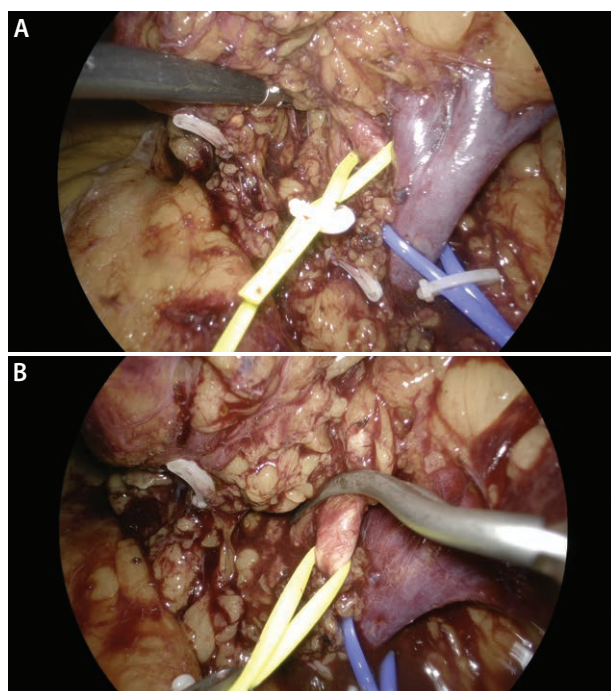

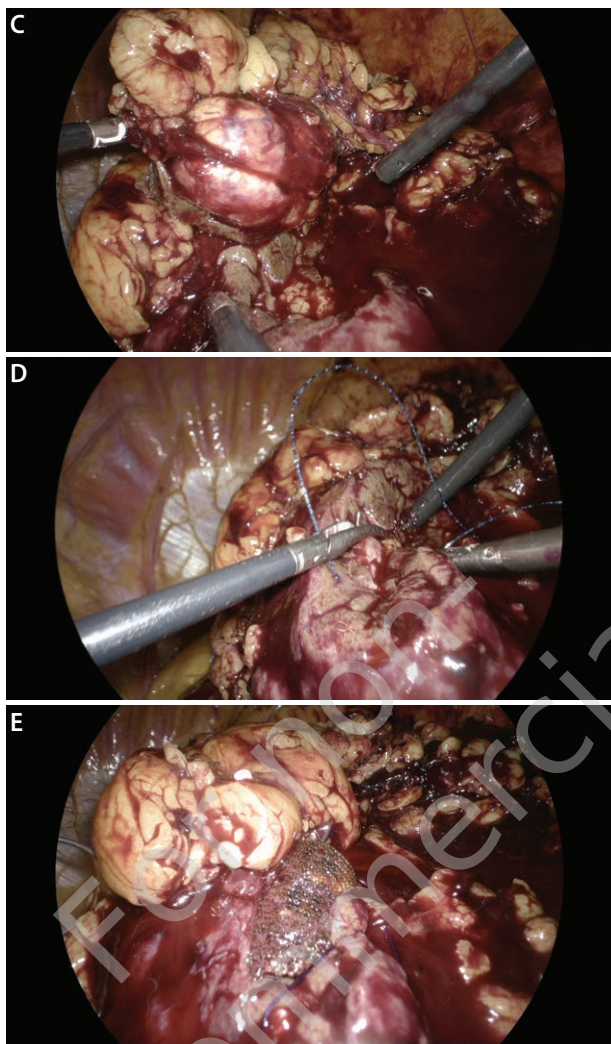

The operation time was 120 minutes with minimal blood loss. The warm ischemia time was 20 minutes. The hospital stay was uneventful. Postoperative pain was moderate (3 points in VAS score). The patient did not require opioids. The patient was discharged on the 3rd postoperative day.

The pathological examination showed clear cell renal cell carcinoma (CCRCC) T1b, grade 2 with negative surgical margins.

In a 12-month follow-up the CT scan of the chest and abdomen showed no pathological lesions and laboratory results were all within the normal range.

DISCUSSION

Although kidney cancer may produce several biochemical factors suggesting its malignancy [2], the most useful and reliable tool for diagnosis is renal mass biopsy [1, 3]. Around 20–30% of small renal masses are benign and a proper diagnosis can allow to avoid operation [4, 5]. It is particularly important in unfit and morbid patients [6–8].

In our case the severe deformity of the thorax and abdomen made renal biopsy unavailable. Nevertheless, we decided to carry out laparoscopic nephron sparing surgery.

According to the best of our knowledge this is the first case presenting such approach in patient with cerebral palsy.

CONCLUSION

Nephron sparing surgery as well as general anesthesia are challenges in patients with severe body malformation. Careful diagnosis and proper surgical technique are crucial for safe and efficient treatment. Laparoscopy is a minimally invasive technique, that may be applied with success.

References

1. Sahni VA, Silverman SG. Biopsy of renal masses: when and why. *Cancer Imaging*. 2009; 9(1): 44-55. <http://doi.org/10.1102/1470-7330.2009.0005>.
2. Sigorski D, Pęksa R, Rogowski W et al. Renal cell carcinoma with alpha-fetoprotein secretion and tissue expression – A case report. *Pol Ann Med*. 2016; 23(1): 240-4.
3. Marconi L, Dabestani S, Lam TB et al. Systematic review and meta-analysis of diagnostic accuracy of percutaneous renal tumour biopsy. *Eur Urol*. 2016; 69(4): 660-73. <http://doi.org/10.1016/j.eururo.2015.07.072>.
4. Srougi V, Kato RB, Salvatore FA et al. Incidence of benign lesions according to tumor size in solid renal masses. *Int Braz J Urol*. 2009; 35(4): 427-31. <http://doi.org/10.1590/s1677-55382009000400005>.
5. Lim CS, Schieda N, Silverman SG. Update on indications for percutaneous renal mass biopsy in the era of advanced CT and MRI. *Am J Roentgenol*. 2019; 1-10. <http://doi.org/10.2214/AJR.19.21093>.
6. Patel HD, Johnson MH, Pierorazio PM et al. Diagnostic accuracy and risks of biopsy in the diagnosis of a renal mass suspicious for localized renal cell carcinoma: systematic review of the literature. *J Urol*. 2016; 195(5): 1340-7. <http://doi.org/10.1016/j.juro.2015.11.029>.
7. Peterson MD, Kamdar N, Hurvitz EA. Age-related trends in cardiometabolic disease among adults with cerebral palsy. *Dev Med Child Neurol*. 2019; 61(4): 484-9. <http://doi.org/10.1111/dmcn.13777>.
8. Whitney DG, Oliverio AL, Kamdar NS et al. Advanced CKD among adults with cerebral palsy: incidence and risk factors. *Kidney Med*. 2020; 2(5): 569-77. <http://doi.org/10.1016/j.xkme.2020.05.012>.

Authors' contributions:

Mirosław Łesiów: 20%; Michał Borowik: 10%; Robert Liss: 10%; Maciej Przudzik: 10%; Roman Łesiów: 10%; Maciej Michalak: 10%; Radosław Grabysa: 10%; Marek Roslan: 20%.

Conflict of interests:

The authors declare no conflict of interest regarding the publication of this article.

Financial support:

None.

Ethics:

The authors had full access to the data and take full responsibility for its integrity.

All authors have read and agreed with the content of the manuscript as written.

The paper complies with the Helsinki Declaration, EU Directives and harmonized requirements for biomedical journals.